

OxyBand And Digital Ischemia, Caroline Fife MD

For the full article click here <https://carolinefifemd.com/2019/02/11/oxyband-and-digital-ischemia/>



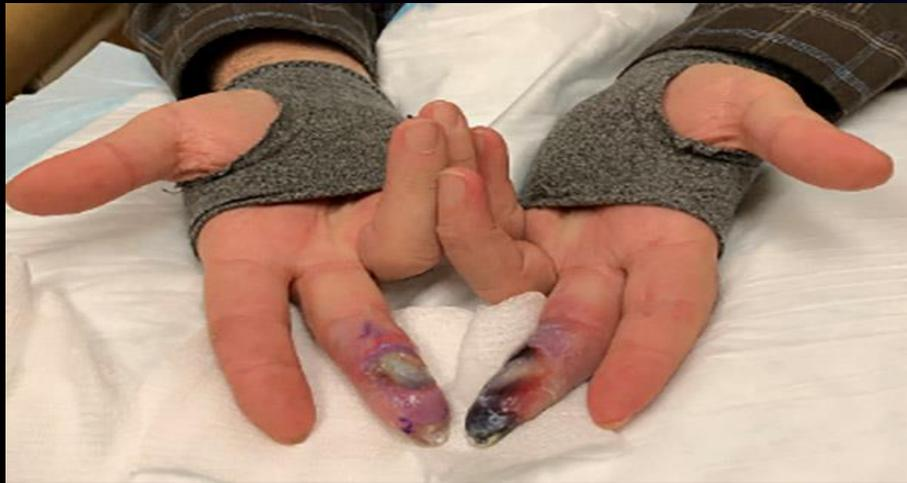

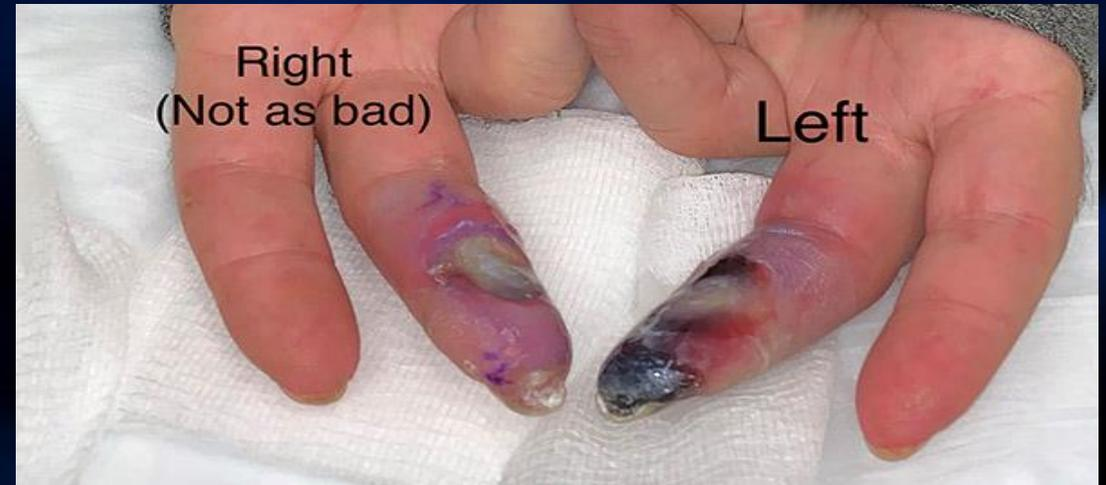

The improvement of the right middle finger was dramatic after 72 hours and after a week there may even be a few granulation tissue buds at the base of the ulcer.

After 72 hours of the OxyBand, the edema of the finger is dramatically reduced and that's what's causing the skin to peel. In a week, the finger is beginning to demarcate.



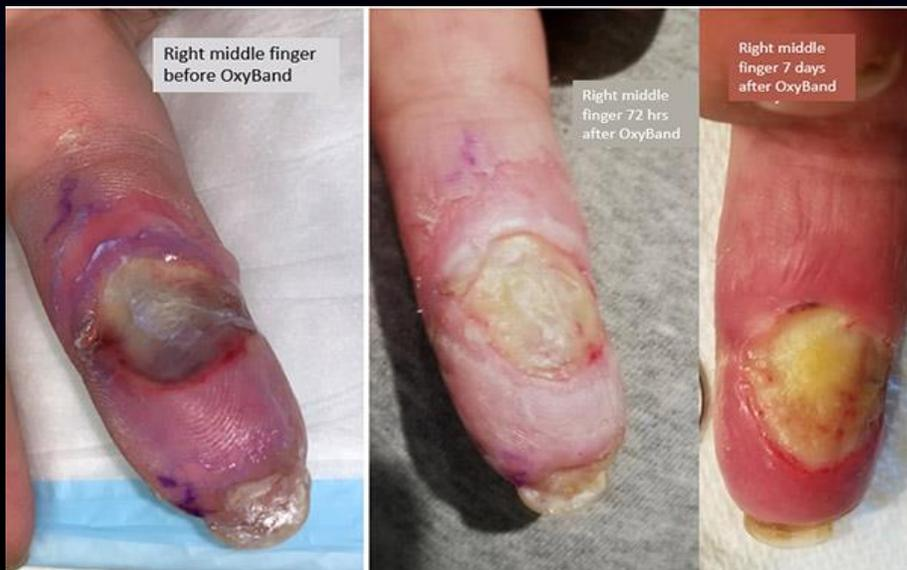

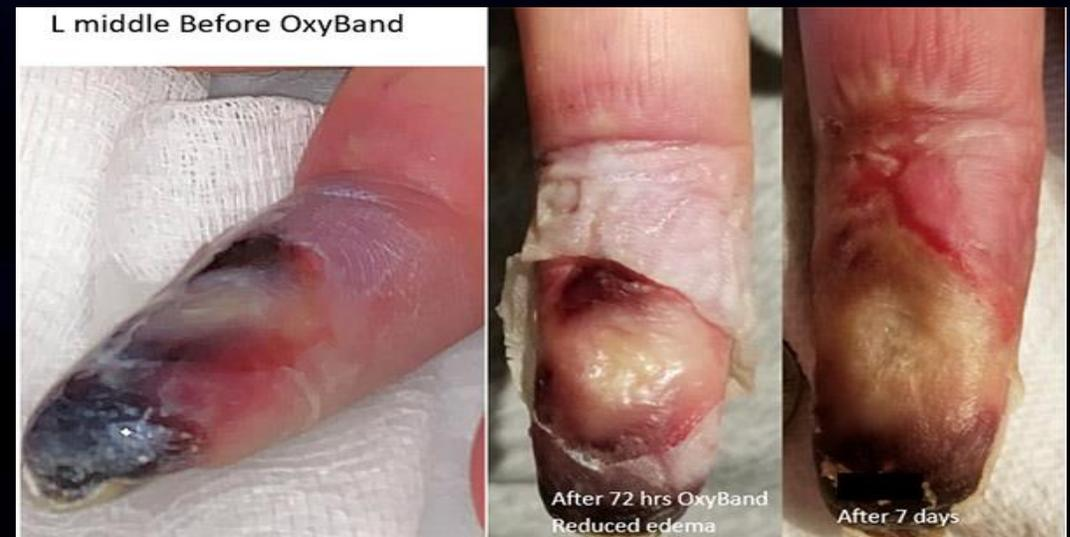

OxyBand And Digital Ischemia, Caroline Fife MD

For the full article click here <https://carolinefifemd.com/2019/02/11/oxyband-and-digital-ischemia/>

The improvements, due to the use of OxyBand, continue to offer positive outcomes.

